

Biodegradation Property of Beta-Tricalcium Phosphate-Collagen Composite in Accordance with Bone Formation: A Comparative Study with Bio-Oss Collagen® in a Rat Critical-Size Defect Model

Eiji Kato, DDS;* Jeffery Lemler, DDS;† Kaoru Sakurai, DDS, PhD;‡ Masahiro Yamada, DDS, PhD§

ABSTRACT

Purpose: The objective of this study was to compare osteoconductivity and biodegradation properties of an in-house fabricated beta-tricalcium phosphate (b-TCP)-collagen composite with those of Bio-Oss Collagen® (Osteohealth, Shirley, NY, USA) using a rat calvarial critical-size defect model.

Materials and Methods: b-TCP-collagen composite material was fabricated by mixing b-TCP granules having a particle size of 0.15 to 0.8 mm and 75% porosity, with bovine dermis-derived soluble collagen sponge. The dry weight ratio of b-TCP granules-to-collagen ratios was 4:1. Bio-Oss Collagen or the b-TCP-collagen composite was used to fill a 5.0 mm-diameter calvarial defect in rats. The defects were evaluated by histological and histomorphological analyses of decalcified histological sections with hematoxylin and eosin staining 6 and 10 weeks, respectively, after surgery.

Results: The defect implanted with the b-TCP composite contained immature bone structures with dense connective tissue in contrast to the abundant fibrous tissue, but no trabecular structure was observed within the defect implanted with Bio-Oss Collagen at 6 weeks postoperatively. Eventually, the defect filled with the b-TCP composite was covered with dense, continuous, mature bone tissue with complete replacement of the graft material. However, in defects filled with Bio-Oss Collagen, only dense connective tissue, containing limited amounts of immature trabecular bone and abundant remnant Bio-Oss particles, was observed. Histomorphological analysis revealed that the b-TCP composite caused greater tissue augmentation with a larger volume of bone tissue observed in the defect and greater bioabsorption of remnant material than Bio-Oss Collagen.

Conclusion: These results indicated that the b-TCP composite has greater osteoconductivity and better biodegradation properties than Bio-Oss Collagen; these properties of the b-TCP-collagen composite complimented bone formation and remodeling.

KEY WORDS: alloplast, bioabsorption, bone regeneration, bone substitute, socket preservation

*President, Implant and Tissue Engineering Dental Network-Tokyo, Tokyo, Japan; †associate professor, Implantology and Periodontics, New York University College of Dentistry, NY, USA; ‡professor and chair, Department of Removable Prosthodontics & Gerodontology, Tokyo Dental College, Chiba, Japan; §principal investigator, Implant and Tissue Engineering Dental Network-Tokyo, Tokyo, Japan, and assistant professor, Department of Removable Prosthodontics & Gerodontology, Tokyo Dental College, Chiba, Japan

Reprint requests: Dr. Masahiro Yamada, Department of Removable Prosthodontics & Gerodontology, Tokyo Dental College 1-2-2 Masago, Mihama-ku, Chiba, 261-8502, Japan; e-mail: masayamada@tdc.ac.jp

Funding: This work was supported by Implant & Tissue Engineering Dental Network-Tokyo.

Conflict of Interest: All authors have no conflicts of interest.

INTRODUCTION

Development of alveolar augmentation procedures such as sinus elevation and alveolar ridge augmentation is still of great concern in implant dentistry. Advancement of the capability of bone substitute would enhance clinical outcomes of bone augmentation. Ideally, the requirements for bone substitute are wide ranging. An

© 2012 Wiley Periodicals, Inc.

DOI 10.1111/j.1708-8208.2012.00467.x

intraosseous defect with a narrow and complex geometry requires flexibility of the bone substitute to allow dense packing. Substantial mechanical strength of the bone substitute would help to maintain the volume of space for bone regeneration, by resisting the pressure of the mucosal/gingival flap in alveolar reconstruction or Schneider's membrane in sinus augmentation. Furthermore, replacement of the bone substitute by *de novo* bone tissue without a reduction in the augmentation volume is favorable for osseointegration of the subsequent implant placement. However, these properties have a paradoxical relationship and, to date, no bone substitute has ever fulfilled all of these properties.

Architectural elaboration is one of the several approaches for enhancement of the clinical efficacy of a bone substitute. Block form gives a bone substitute mechanical strength to retain the volume of tissue augmentation against external forces. The application becomes restricted only with a flattened ridge but not to the bone cavities such as intraosseous defects and maxillary sinus. Moreover, there are concerns regarding cellular entry, angiogenesis, and tissue ingrowth within a block bone substitute. When using a porous structure that allows tissue ingrowth, there is a reduction in the mechanical strength of the block material, without changes in flexibility. In contrast, using a particle form bone substitute allows packing of a bone cavity and loading of the substitute onto the alveolar ridge, regardless of the size, dimensions, surface morphology, or geometry of the recipient site. However, the mass of loaded particles tends to be susceptible to the effect of external compressive force. This requires a great deal of effort to prevent collapse of the site grafted with bone substitute particles. Hence, other ingenuity in addition to architectural designing is necessary for further development of bone substitute.

Fabrication of a composite material with a combination of inorganic particles and organic components such as purified collagen or biodegradable polymers was another promising strategy for the development of the ideal bone substitute. Collagen-based composite materials have been extensively explored in the literature.^{1–3} Collagen is the most abundant protein in animals, and its purified derivatives exhibit bioabsorbable properties and excellent biocompatibility. Collagen has excellent flexibility that permits a large variety of physical forms, such as a sponge, membrane, and

hydrogel.⁴ Moreover, as a drug delivery vehicle for exogenous growth factors, it allows a favorable sustained release, along with simple diffusion and matrix degradation, thus enabling a prolonged supply of the impregnated agent into the local tissue. On the other hand, a collagen matrix needs to be combined with a solid bone substitute such as inorganic particles to reinforce the inherently weak mechanical strength of the collagen matrix. Among many trials, a composite material, consisting of bovine bone mineral particles and a purified procaine collagen matrix sponge (Bio-Oss Collagen®, Osteohealth, Shirley, NY, USA) in a ratio of 9:1, has been proven to exhibit favorable osteoconductivity, space-making properties, and clinical efficacy. However, bovine bone mineral particles have low bioabsorbability, thus remaining in new bone tissue.

Beta-tricalcium phosphate (b-TCP) is one of the representative calcium phosphate-based alloplastic materials that exhibit biodegradation properties, defined as the replacement of implanted material by newly formed organs. The material has been widely applied in orthopedic and alveolar reconstruction surgery. It biodegrades relatively slowly, which is generally recognized to be in harmony with bone modeling.^{5,6} This is based upon a high water solubility, which enables dissolution in tissue fluid and absorption by osteoclasts *in vivo*.^{5–8} b-TCP also has substantial physical strength; it provides a three-dimensional scaffold for bone regeneration against the pressure of tissue shrinkage.⁹ Moreover, b-TCP has the potential to function as a source of calcium and phosphate ions for the local tissue during the degradation process, which possibly results in stimulation of osteoblastic function and promotion of bone formation. In the light of these physicochemical and biological characteristics of b-TCP, we hypothesized that the b-TCP–collagen composite material would rival or surpass Bio-Oss Collagen in osteoconductivity and space-making property and would show nearly complete replacement by bone tissue during the healing period because of its excellent biodegradation property in contrast with the poor absorption property of Bio-Oss Collagen. The purpose of this study was to evaluate the osteoconductive and biodegradable characteristics of b-TCP–collagen composite material in a rat calvarial critical-size defect model in comparison with Bio-Oss collagen.

MATERIALS AND METHODS

Preparation of the b-TCP–Collagen Composite Material

The b-TCP–collagen composite material was prepared by Olympus Terumo Biomaterials Corp. (Tokyo, Japan). The b-TCP granules were prepared by mechanochemical synthesis. Briefly, a mixed slurry was prepared by wet-mixing calcium hydrogen phosphate and calcium carbonate with a calcium/phosphate molar ratio of 1.5. Subsequently, the mixed slurry was ground into a powder by friction. This then resulted in the formation of calcium-deficient hydroxyapatite by mechanochemical reaction. After drying and modeling with deflocculant, a b-TCP block was synthesized by sintering the modeled material at 1,050°C. The b-TCP had a calcium/phosphate molar ratio of 1.5 with 75% porosity. The block was crushed into a powder and then sieved to obtain granules measuring 0.15 to 0.8 mm in diameter.

The collagen component of the b-TCP–collagen composite material was prepared according to methodology previously described in the literature.¹⁰ Briefly, original collagen fibers were obtained from bovine dermal connective tissue. Atelocollagen, which was first subjected to protease (pepsin) treatment to remove teropeptide, was arranged either into fibrous collagen by neutralization with phosphate-buffered saline at 37°C or

into heat-denatured collagen by high-temperature heat treatment at 60°C. Subsequently, the 0.15- to 0.8-mm b-TCP granules were blended into the collagen mixture, during which the heat-denatured collagen was mixed with the fibrous collagen at a volume ratio of 1:9. After lyophilization, the b-TCP–collagen composite was cross-linked into a spongy form by heat dehydration at 110°C for 6 hours.

The dry weight ratio of b-TCP granules to collagen was 4:1. The appearance of the composite was that of a typical collagen sponge. This indicated that a collapse of the structural integrity of collagen sponge due to addition of b-TCP granules had been almost completely avoided (Figure 1A). A soft x-ray image (65 kVp, 8.0 mA in power; Takara Medical DX-68, Takara Medical Inc., Fukuoka, Japan) and a microcomputerized tomography-based volume rendering image (μ CT 40, Scanco Medical AG, Bassersdorf, Switzerland) using a contrast threshold obtained by imaging a coin suggested that the inherent mineral density of the composite with the 4:1 ratio was relatively low (see Figure 1, B and C). The composite with the 4:1 ratio was apparently flexible and elastic, in contrast with the relatively delicate texture of the commercial bovine bone-collagen composite (Bio-Oss Collagen). For this reason, the composite with the 4:1 ratio was expected to have superior operability and physical properties for defect filling.

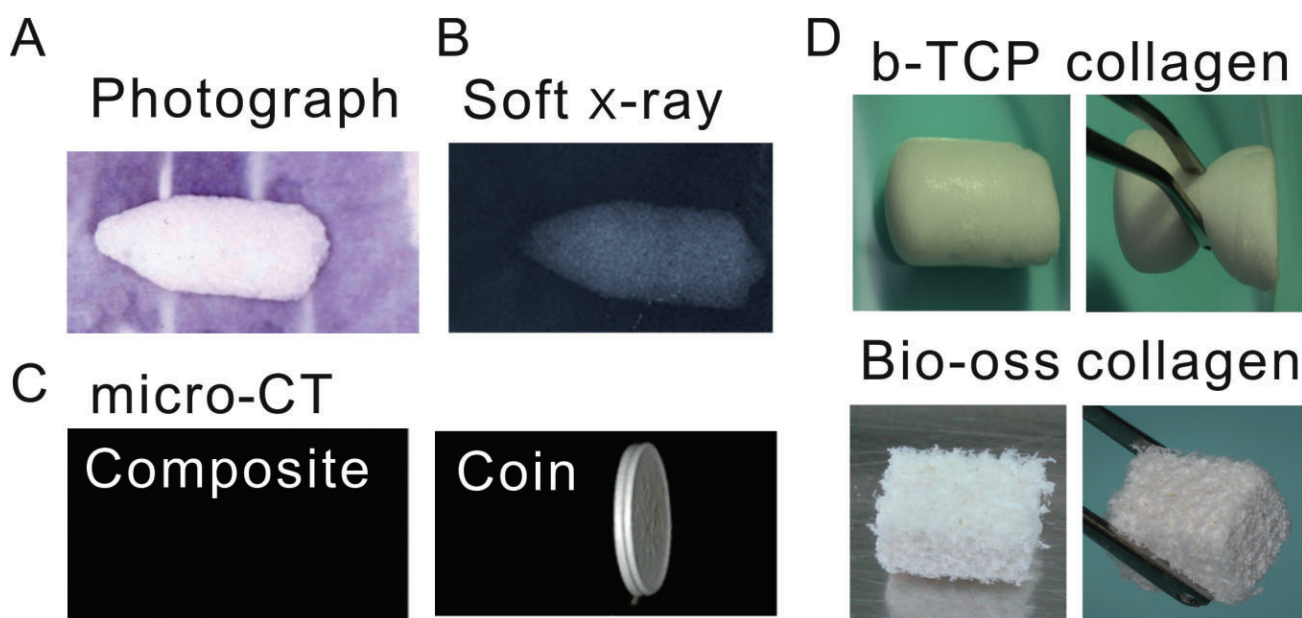

Figure 1 (A) Photographs, (B) soft x-ray images, and (C) microcomputerized tomography image, taken using a coin as calibration threshold, of beta-tricalcium phosphate (b-TCP)–collagen composite material. (D) b-TCP–collagen composite or Bio-Oss Collagen is pinched with forceps exerting equal force.

Therefore, the composite with the 4:1 ratio was employed in this study. The composite and Bio-Oss Collagen were prepared in the shape of discs which were 5.0 mm in diameter and 2.0 mm in thickness.

Animal Surgery

Fourteen-week-old male Sprague-Dawley rats were anesthetized by inhalation of 1.2% isoflurane. The parietal region was shaved and scrubbed with 10% povidone iodine solution, and the cranium was carefully exposed after skin and periosteal incision. The flat surfaces of the cranium were selected for critical bone defects. Two circular, bicortical cranial bone defects of 5.0 mm diameter were created across the sagittal suture between the coronal and lambdoid sutures using a trephine bur (Figure 2A). Care was taken to avoid injury to the dura

mater and other deep tissues. Subsequently, the b-TCP–collagen composite was placed in one defect and the Bio-Oss Collagen in the other in each rat (see Figure 2A). To verify the validity of the size of the defect, the defect was created in another rat, which did not receive any material implantation. The defects were covered with an absorbable collagenous barrier membrane (BioMend®, Zimmer, Inc., Warsaw, IN, USA) prior to placing skin sutures.

This study was conducted at the laboratory of Hamri Co., Ltd. (Ibaraki, Japan). The animals were maintained according to the National Institutes of Health (NIH) Guide for the Care and Use of Laboratory Animal. The animal experiment protocols were approved by the laboratory Animal Care Committee of Hamri Co., Ltd. (Ibaraki, Japan).

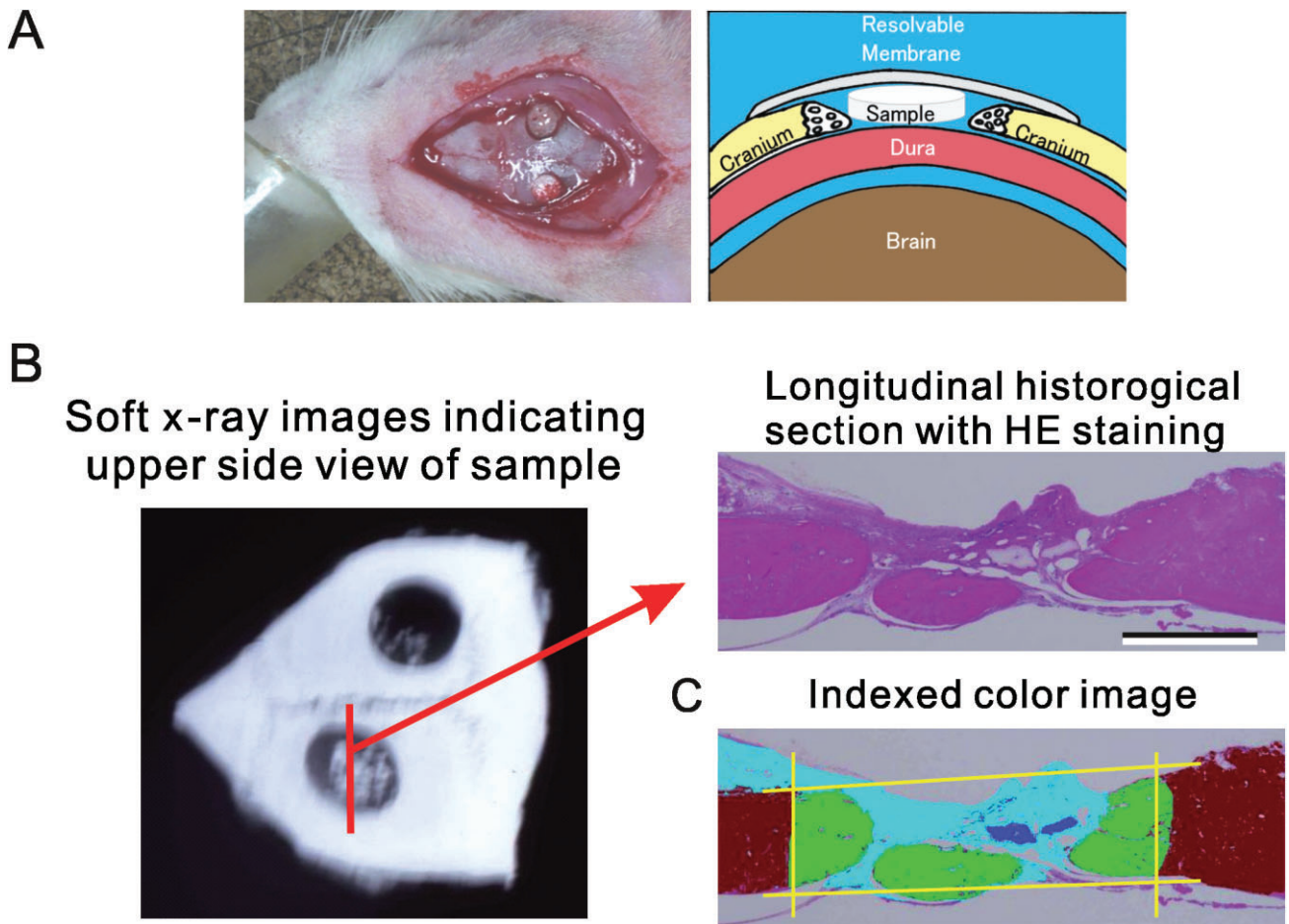

Figure 2 (A) Top-view image of two rat calvarial critical-size defects across the sagittal suture, and scheme showing positioning of the implanted material in the bone defect. (B) Upper side view soft x-ray image of a sample (left) and a histological section stained with hematoxylin and eosin (HE) (right), showing preparation of the histological sections in the sagittal direction of the artificial defect and the cranial bone. (C) Color coding example for histomorphological measurements based on the structures in the defect, including new bone (green), original bone (red), new nonosseous tissue (light blue), and remnant beta-tricalcium phosphate particles (blue).

Histological Specimen Preparation and Histological and Histomorphometrical Analysis

Animals were sacrificed at 6 and 10 weeks ($n = 4$) postoperatively. All the cranial bones were removed and fixed for 1 week in 10% neutral buffered formalin for 3 days, and then decalcified in 10% ethylenediamine tetraacetic acid for 10 days. Decalcified specimens were dehydrated in ascending grades of ethanol and embedded in paraffin wax. Embedded samples were sectioned (3.5- μ m serial slices) using a microtome in the sagittal direction of the artificial defect and the cranial bone (see Figure 2B). Sections were stained with hematoxylin and eosin. Histological observation and photography were performed for sections of the middle portion of each cavity, using a light microscope (BX51; Olympus, Tokyo, Japan) and a digital still camera (DP72; Olympus). The histological images were color coded and histomorphologically measured according to the structures observed within the defect, including new bone (green), original bone (red), new nonosseous tissue (light blue), and remnant b-TCP or Bio-Oss particles (blue).

These measurements were recorded as a percentage of the total defect area. The defect area subjected to analysis was sectioned using lines connecting the edges of the defect margin (see Figure 2C) using an image analyzer (ImageJ; NIH, Bethesda, MD, USA). The image analyzer was used according to the definitions stated below for various areas in the defect:

New tissue area: the area comprising tissues other than generated bone.

New bone area: the area of newly formed bone.

Remnant defect area: the area devoid of any tissue or material.

Remnant material area: the area comprising remnant-implanted material.

Statistical Analyses

Statistical analysis was performed using a commercial computer program (SPSS, Standard Version, SPSS Japan, Tokyo, Japan). Bonferroni multiple comparison and Student's *t*-test were used after the repeated two-way analysis of variance (ANOVA) to compare the defects filled with b-TCP–collagen composite and those filled with Bio-Oss Collagen. This was also compared for the same material between healing periods, with regard to the percentage of new tissue, new bone, remnant

defect, and remnant material area. Statistical significance was set at $p < .05$.

RESULTS

Histological Observation of Defect Healing

After 6 weeks of healing, only limited formation of a fibrous-like tissue, without any observable bone tissue, was seen in the defect that had received no material implantation (Figure 3A). The defect implanted with Bio-Oss Collagen demonstrated newly formed trabeculae with relatively high maturity, mainly near the edge of the defect. Dense connective tissue formation was observed around the voids, containing a bone-like structure without osteocytes, suggesting that this was remnant Bio-Oss Collagen (see Figure 3B). In contrast, the defect implanted with the b-TCP composite demonstrated a marked amount of thick and dense trabecular bone within relatively dense connective tissue, not only at the edge but also in the center of the defect (see Figure 3C). The voids with surrounding connective tissue were observed in the ventral part of the defect, which faced the dura mater.

After 10 weeks, the defect implanted with Bio-Oss Collagen showed trabecular formation to some extent on the remnant Bio-Oss material but did not show complete closure of the defect with newly formed bone (see Figure 3D). The thickness of the tissue within the defect implanted with the Bio-Oss Collagen was apparently less than that of the original cortical bone. In contrast, thick, dense, and compacted bone tissue almost completely closed the defect implanted with the b-TCP composite. The thickness of the newly formed bone was equivalent to that of the original bone. A minimal amount of small remnant composite particles was observed in the ventral region of the defect (see Figure 3E).

High magnification images at 10 weeks postoperatively demonstrated that the defect implanted with Bio-Oss Collagen contained immature trabecular bone (see Figure 3F, asterisks) within a dense fibrous network with vascular canals (see Figure 3F, triangles). Bio-Oss residuals remained visible (see Figure 3F, arrowheads) throughout the region. In contrast, the b-TCP composite had mainly been replaced by mature bone tissue with haversian canals (see Figure 3G, asterisks) and had the appearance of cortical bone tissue.

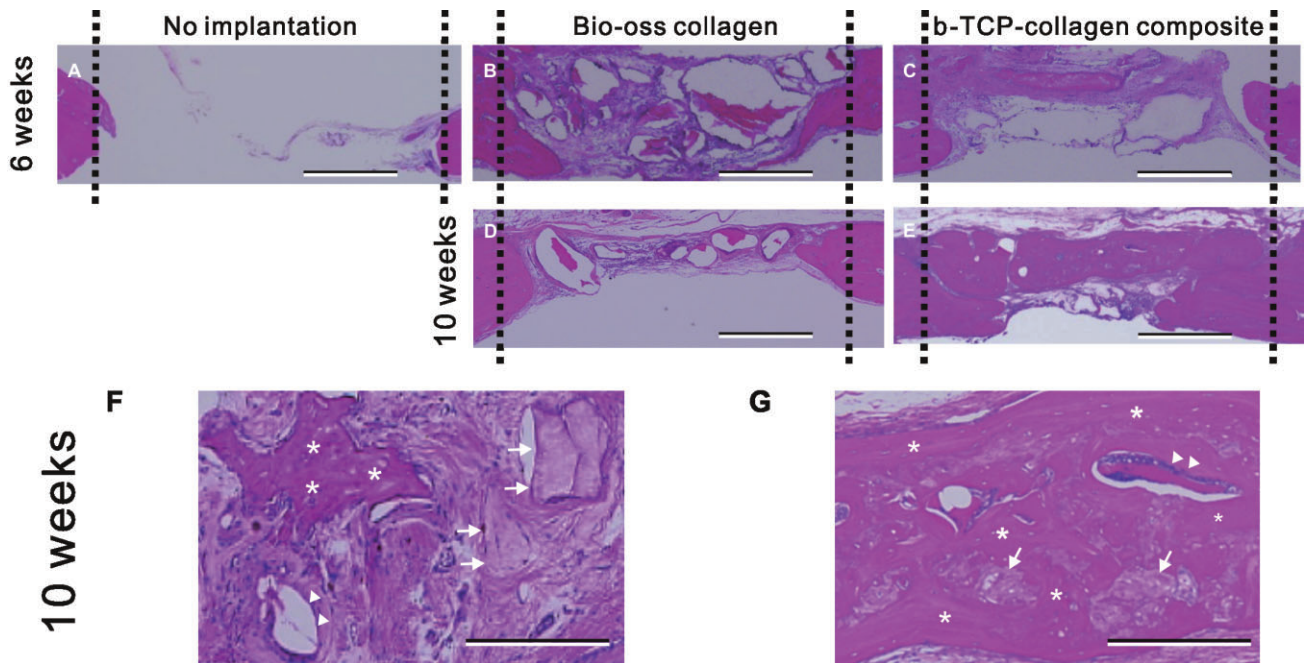

Figure 3 Representative histological sections stained with hematoxylin and eosin at 6 and 10 weeks postoperatively. Lower magnification images ($\times 2.0$ magnification) showing the entire bone defect implanted with or without Bio-Oss Collagen or beta-tricalcium phosphate (b-TCP)-collagen composite (from A to E) and higher magnification images ($\times 20$ magnification) showing the center of the bone defect implanted with b-TCP–collagen composite (F and G). Bars indicate 2.0 mm in A–E and 0.5 mm in F and G.

Histomorphological Evaluation of Tissue Augmentation in the Defects

Two-way ANOVA indicated that there was no significant interaction between the healing time and implanted materials in terms of the percentage of new tissue area and residual material area (Figure 4, A–D). However, there was a significant difference between the defects implanted with the b-TCP–collagen composite and the Bio-Oss Collagen in terms of the percentage of new tissue area at week 6, new bone area at week 10, remnant defect area at week 10, and residual material area at weeks 6 and 10. There was a significant difference between the healing times in the percentage of new tissue area, new bone area, and residual material area of the defect implanted with the b-TCP–collagen composite and in the percentage of residual material area of the defect implanted with the Bio-Oss Collagen.

The defect implanted with the b-TCP–collagen composite was greater in terms of the percentage of new bone area at 6 weeks postoperatively than the defect implanted with the Bio-Oss Collagen at this time point (see Figure 4A). Although the percentage of new tissue area reduced, when measured at 6 to 10 weeks (see Figure 4A), implantation of the b-TCP–collagen composite yielded a substantial increase in new bone area

during the healing period, in contrast to the defect implanted with the Bio-Oss Collagen; the new bone area in the former defect was over three times greater than that in the latter defect (see Figure 4B).

The percentage of remnant defect area remained less than 40% in the defect implanted with the b-TCP composite, whereas this value remained 40% or more in the defect implanted with the Bio-Oss Collagen; this was 1.8 times greater than that in the defect implanted with the b-TCP composite (see Figure 4C).

The percentage of residual material area was reduced with the healing period both in the defect implanted with the b-TCP composite and in the defect implanted with the Bio-Oss Collagen. This value was consistently two times lower in the defect implanted with the b-TCP–collagen composite than that implanted with the Bio-Oss Collagen. The value changed from 10 to 3% in the defect implanted with the b-TCP composite and from 19 to 10% in the defect implanted with the Bio-Oss Collagen (see Figure 4D).

DISCUSSION

In light of clinical benefits, bone substitutes must have mechanical property and osteoconductivity to support the bone healing process, with prevention of collapse in

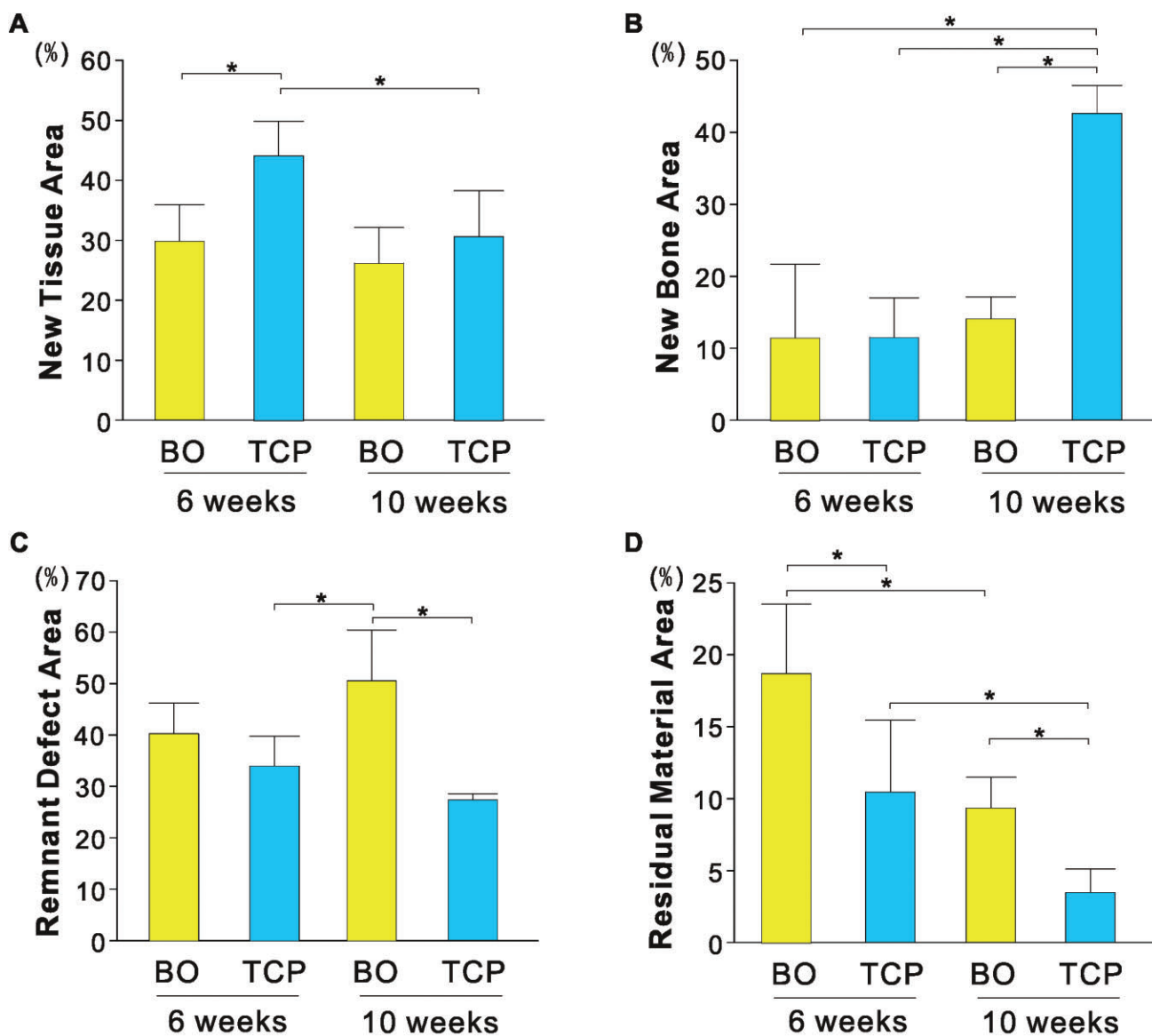

Figure 4 Histograms showing 6- and 10-week histomorphological results for the percentage of new tissue area (A), new bone area (B), remnant defect area (C), and residual material area (D) in the defect implanted with Bio-Oss Collagen (BO) and in that implanted with b-TCP composite (TCP). Data are shown as mean $\pm$ SD ($n = 4$). * $p < .05$, significant difference between the materials or between healing periods for each material (Bonferroni multiple comparison or Student's t -test).

the augmentation region. In this study, the osteoconductivity and biodegradation property of a collagen-based composite material were evaluated using a rat calvarial critical-size defect model. The defect passed through the calvarial bone, which forced the implant material to undergo intracranial pressure from the side of the dura mater (approximately 10 mmHg in rats).¹¹ This pressure could simulate the mucosal tissue shrinkage and compressive pressure of Schneider's membrane. In addition, the calvarial bone consisted mainly of cortical bone with minimal amounts of bone marrow cells. This provided a limited source of cells of osteogenic lineage when

compared with other models with different bone sites such as the femur, where periosteal, endosteal, or bone stromal cells and their interactions are involved in healing.^{12,13} This experimental model could therefore test the mechanical stability and the osteoconductivity of the implant material in a simulated extraction socket, sinus cavity, and/or large alveolar defect.

The histological observations of the defect without material implantation after 6 weeks of healing indicated that the bone defects of 5.0 mm diameter used in this study were indeed the critical size for bone regeneration in rat calvaria.^{14,15} Within this experimental bone defect

model, the b-TCP–collagen composite yielded substantial new bone formation over time, without collapse of the implanted area. The critical-size defect healed almost completely not only through bone elongation from the bony walls of the defect but also through trabecular formation at the center of the defect. The trabecular bone had a thick, compacted, matured, and continuous structure, similar to that of the original cortical bone structure. In contrast, newly formed tissue in the defect implanted with the Bio-Oss Collagen consisted mainly of dense connective tissue. The contents of this defect included only immature trabecular bone surrounding the remnant material, and the thickness of this new growth was apparently less than that of the original cortical bone.

Histomorphometrical analysis supported the histological observation and revealed a substantial increase in new bone area in the defect implanted with the b-TCP composite. The newly formed tissue formation that occurred during the early healing phase and the new bone formation that occurred during the late healing phase were greater than those in the defect implanted with the Bio-Oss Collagen. Progressive tissue generation by the b-TCP–collagen composite was also supported by a consistent reduction in the percentage of remnant defect area as compared with that of the Bio-Oss Collagen. These results suggested that the b-TCP composite material exhibited excellent osteoconductivity and mechanical stability. These properties of the b-TCP–collagen composite may be sufficient to overcome the limitations of the available osteogenic cellular supplements, as well as to resist the compressive forces from the surrounding tissues, such as a mucosal flap or Schneider's membrane, for prevention of collapse of a grafted region.

The bioabsorption properties, which are lacking on bovine bone mineral, of b-TCP would contribute to greater osteoconductivity of the b-TCP composite than that of the Bio-Oss Collagen. b-TCP in the composite should release calcium ions into the surrounding environment upon dissolution. These ions could modulate osteoblastic viability, motility, proliferation, and differentiation through activation of calcium-sensing receptors, enhancement of calcium influx into cells, and subsequent intracellular calcium signaling pathways.^{16,17} A basic chemical study evidenced that b-TCP has an inherent bioabsorbable property determined by the solubility product constant. Furthermore, b-TCP is

markedly more soluble than synthetic hydroxyapatite.^{6,18} In addition, the increased porosity of b-TCP granules resulted in accelerated dissolution in liquids under circulating conditions due to an increase in the granular surface area. The porosity of the b-TCP granules used in the present study (75%) was relatively higher than that of commercially available b-TCP granules used in previous *in vivo* and human studies.^{19–22} This implies that the b-TCP granules were progressively dissolved even within the collagen sponge and indicates that the b-TCP–collagen composite material has the potential to promote bone formation by enhancing osteoblastic function through calcium supplementation, in contrast to the Bio-Oss Collagen.

The implanted b-TCP composite was eventually replaced with mature living bone tissue containing Haversian canals and vascular structures with progressive disappearance of the implanted composite. These observations indicated that the b-TCP–collagen composite exhibited bioabsorption properties that aid bone modeling and remodeling. Histomorphometrical analysis demonstrated that the percentage of residual material surface area was consistently lower in the defect implanted with the b-TCP composite material than in the defect implanted with the Bio-Oss Collagen at both weeks 6 and 10. The value in the defect implanted with the b-TCP composite was reduced to less than 5% at week 10, as compared with approximately 10% in the defect implanted with the Bio-Oss composite. Although substantial reduction of the percentage of residual material within the healing period was seen in the defect implanted with both types of composite material, the b-TCP particles in the composite material that was replaced by new bone completely disappeared. In contrast, the newly formed dense connective tissue in the defect implanted with the Bio-Oss Collagen contained apparent residual particles of the Bio-Oss material, thus demonstrating that only the collagen component had been replaced by dense connective tissue and that the Bio-Oss particles were merely surrounded but not absorbed by the newly formed tissue.

The physicochemical properties of b-TCP and the enzymatic characteristics of collagen components may underlie the biodegradation of the b-TCP composite. Collagen components in the composite used in this study included insoluble fibrous collagens and water-soluble heat-denatured collagens. Heat-denatured collagen underwent a dissolution reaction with tissue

fluids. Meanwhile, fibrous collagen was decomposed by collagenase, which is secreted by many types of cells, including neutrophils, macrophages, endothelial cells, fibroblasts, and osteoblasts.^{23,24} Hence, the degradation of two different types of collagen fibers provided the space for cellular invasion and subsequent tissue growth within the composite, without causing its structure to collapse. Moreover, bioabsorption of b-TCP was considered to occur via two processes: chemical dissolution within tissue fluids and cellular absorption by multinucleated giant cells, such as osteoclasts.^{6,25,26} The b-TCP components in the composite underwent initial dissolution within the tissue fluid. After trabecular deposition on the material, gradual replacement by bone tissue occurred via incorporation into the bone remodeling cycle.⁶ Theoretically, these inherent properties facilitated the biodegradation process of the composite material in coordination with bone modeling and remodeling, without reducing the niche for bone regeneration.

Collagen is the most useful matrix for the fabrication of a composite comprising biomaterial and inorganic materials.^{1–3,27–29} Many types of collagen-based inorganic composite materials have been reported in the literature. There are many inherent advantages to the use of a collagen matrix in combination with inorganic materials as a bone substitute. A collagen matrix has an excellent excipient property that facilitates compressing or trimming to adapt to a defect's shape. Moreover, incorporation of granular material into a collagen matrix is likely to retain the granules at the grafting region rather than direct loading of only granules at the region. A spongy form of collagen matrix may help to retain blood clots from the host bone; these clots contain autogenous proteins and regenerating bone cells.

Moreover, the favorable sustained-release action of the collagen matrix would be advantageous for localized delivery of liquid exogenous growth agents, such as recombinant bone morphogenetic protein and organic as well as inorganic chemical compounds.^{30–33} In this study, a water-soluble calcium phosphate compound was employed as a composite material within a collagen matrix. Evidence suggests that an excessive local concentration of calcium ions induces osteoblastic cell death and dysfunction as a result of distorted cellular calcium metabolism.^{34–36} The collagen component of the composite may moderate the release of calcium ions from b-TCP granules into the defect region. This would encourage osteogenic cell growth and contribute to

substantial bone healing, as was observed in this study. Accurate quantification of the calcium ions released from the composite would be an interesting topic for future research.

This study demonstrated that the osteoconductivity and biodegradation property of b-TCP–collagen composites are superior to those of the clinically well-known collagen composite material, Bio-Oss Collagen. This material promises to yield a favorable outcome when used in bone augmentation procedures for site development prior to implant placement.

REFERENCES

1. Ngiam M, Liao S, Patil AJ, Cheng Z, Chan CK, Ramakrishna S. The fabrication of nano-hydroxyapatite on PLGA and PLGA/collagen nanofibrous composite scaffolds and their effects in osteoblastic behavior for bone tissue engineering. *Bone* 2009; 45:4–16.
2. Suzuki Y, Kamakura S, Honda Y, et al. Appositional bone formation by OCP-collagen composite. *J Dent Res* 2009; 88:1107–1112.
3. Walsh WR, Vizesi F, Cornwall GB, Bell D, Oliver R, Yu Y. Posterolateral spinal fusion in a rabbit model using a collagen-mineral composite bone graft substitute. *Eur Spine J* 2009; 18:1610–1620.
4. Patino MG, Neiders ME, Andreana S, Noble B, Cohen RE. Collagen as an implantable material in medicine and dentistry. *J Oral Implantol* 2002; 28:220–225.
5. Kamitakahara M, Ohtsuki C, Miyazaki T. Review paper: behavior of ceramic biomaterials derived from tricalcium phosphate in physiological condition. *J Biomater Appl* 2008; 23:197–212.
6. Yamada M, Shiota M, Yamashita Y, Kasugai S. Histological and histomorphometrical comparative study of the degradation and osteoconductive characteristics of alpha- and beta-tricalcium phosphate in block grafts. *J Biomed Mater Res B Appl Biomater* 2007; 82:139–148.
7. Ducheyne P, Radin S, King L. The effect of calcium phosphate ceramic composition and structure on in vitro behavior. I. dissolution. *J Biomed Mater Res* 1993; 27:25–34.
8. Nakayama H, Kawase T, Kogami H, et al. Evaluation by bone scintigraphy of osteogenic activity of commercial bioceramics (porous beta-TCP and HAp particles) subcutaneously implanted in rats. *J Biomater Appl* 2010; 24:751–768.
9. Dorozhkin SV. Calcium orthophosphate cements for biomedical application. *J Mater Sci* 2008; 43:3028–3057.
10. Koide M, Osaki K, Konishi J, et al. A new type of biomaterial for artificial skin: dehydrothermally cross-linked composites of fibrillar and denatured collagens. *J Biomed Mater Res* 1993; 27:79–87.
11. Gabrielian L, Willshire LW, Helps SC, van den Heuvel C, Mathias J, Vink R. Intracranial pressure changes following

- traumatic brain injury in rats: lack of significant change in the absence of mass lesions or hypoxia. *J Neurotrauma* 2011; 28:2103–2111.
12. Gomes PS, Fernandes MH. Rodent models in bone-related research: the relevance of calvarial defects in the assessment of bone regeneration strategies. *Lab Anim* 2011; 45:14–24.
 13. Ueno T, Yamada M, Suzuki T, et al. Enhancement of bone-titanium integration profile with UV-photofunctionalized titanium in a gap healing model. *Biomaterials* 2010; 31:1546–1557.
 14. Aybar Odstreil A, Territoriale E, Missana L. An experimental model in calvaria to evaluate bone therapies. *Acta Odontol Latinoam* 2005; 18:63–67.
 15. Schmitz JP, Hollinger JO. The critical size defect as an experimental model for craniomandibulofacial nonunions. *Clin Orthop Relat Res* 1986; 205:299–308.
 16. Blair HC, Schlesinger PH, Huang CL, Zaidi M. Calcium signalling and calcium transport in bone disease. *Subcell Biochem* 2007; 45:539–562.
 17. Zayzafoon M. Calcium/calmodulin signaling controls osteoblast growth and differentiation. *J Cell Biochem* 2006; 97:56–70.
 18. Li X, Ito A, Sogo Y, Wang X, LeGeros RZ. Solubility of Mg-containing beta-tricalcium phosphate at 25 degrees C. *Acta Biomater* 2009; 5:508–517.
 19. Kasten P, Beyen I, Niemeyer P, Luginbuhl R, Böhner M, Richter W. Porosity and pore size of beta-tricalcium phosphate scaffold can influence protein production and osteogenic differentiation of human mesenchymal stem cells: an in vitro and in vivo study. *Acta Biomater* 2008; 4:1904–1915.
 20. Knabe C, Koch C, Rack A, Stiller M. Effect of beta-tricalcium phosphate particles with varying porosity on osteogenesis after sinus floor augmentation in humans. *Biomaterials* 2008; 29:2249–2258.
 21. Martinez A, Franco J, Saiz E, Guitian F. Maxillary sinus floor augmentation on humans: packing simulations and 8 months histomorphometric comparative study of anorganic bone matrix and beta-tricalcium phosphate particles as grafting materials. *Mater Sci Eng C Mater Biol Appl* 2010; 30:763–769.
 22. Zerbo IR, Zijdeveld SA, de Boer A, et al. Histomorphometry of human sinus floor augmentation using a porous beta-tricalcium phosphate: a prospective study. *Clin Oral Implants Res* 2004; 15:724–732.
 23. Verrier S, Meury TR, Kupcsik L, Heini P, Stoll T, Alini M. Platelet-released supernatant induces osteoblastic differentiation of human mesenchymal stem cells: potential role of BMP-2. *Eur Cell Mater* 2010; 20:403–414.
 24. Xia Z, Triffitt JT. A review on macrophage responses to biomaterials. *Biomed Mater* 2006; 1:R1–R9.
 25. Eggli PS, Muller W, Schenk RK. Porous hydroxyapatite and tricalcium phosphate cylinders with two different pore size ranges implanted in the cancellous bone of rabbits. A comparative histomorphometric and histologic study of bony ingrowth and implant substitution. *Clin Orthop Relat Res* 1988; 232:127–138.
 26. Lu JX, Gallur A, Flautre B, et al. Comparative study of tissue reactions to calcium phosphate ceramics among cancellous, cortical, and medullar bone sites in rabbits. *J Biomed Mater Res* 1998; 42:357–367.
 27. Flocea P, Popa M, Munteanu F, Verestiuc L. Collagen-hydroxyapatite composites with applications as bone substitutes: synthesis and characterisation. *Rev Med Chir Soc Med Nat Iasi* 2009; 113:286–292.
 28. Sculean A, Chiantella GC, Windisch P, Arweiler NB, Brex M, Gera I. Healing of intra-bony defects following treatment with a composite bovine-derived xenograft (Bio-Oss Collagen) in combination with a collagen membrane (Bio-Gide PERIO). *J Clin Periodontol* 2005; 32:720–724.
 29. Zou C, Weng W, Cheng K, et al. Porous beta-tricalcium phosphate/collagen composites prepared in an alkaline condition. *J Biomed Mater Res A* 2008; 87:38–44.
 30. Morin R, Kaplan D, Perez-Ramirez B. Bone morphogenetic protein-2 binds as multilayers to a collagen delivery matrix: an equilibrium thermodynamic analysis. *Biomacromolecules* 2006; 7:131–138.
 31. Okazaki M. Creation of highly functional CO3Ap-collagen scaffold biomaterials. *Dent Mater J* 2010; 29:1–8.
 32. Yamada M, Kojima N, Att W, Minamikawa H, Sakurai K, Ogawa T. Improvement in the osteoblastic cellular response to a commercial collagen membrane and demineralized freeze-dried bone by an amino acid derivative: an in vitro study. *Clin Oral Implants Res* 2011; 22:165–172.
 33. Yamada M, Kubo K, Ueno T, et al. Alleviation of commercial collagen sponge- and membrane-induced apoptosis and dysfunction in cultured osteoblasts by an amino acid derivative. *Int J Oral Maxillofac Implants* 2010; 25:939–946.
 34. Link DP, van den Dolder J, Wolke JG, Jansen JA. The cytocompatibility and early osteogenic characteristics of an injectable calcium phosphate cement. *Tissue Eng* 2007; 13:493–500.
 35. Saunders R, Szymczyk KH, Shapiro IM, Adams CS. Matrix regulation of skeletal cell apoptosis III: mechanism of ion pair-induced apoptosis. *J Cell Biochem* 2007; 100:703–715.
 36. Yamada M, Minamikawa H, Ueno T, Sakurai K, Ogawa T. N-acetyl cysteine improves affinity of beta-tricalcium phosphate granules for cultured osteoblast-like cells. *J Biomater Appl* 2012. In press.

Copyright of Clinical Implant Dentistry & Related Research is the property of Wiley-Blackwell and its content may not be copied or emailed to multiple sites or posted to a listserv without the copyright holder's express written permission. However, users may print, download, or email articles for individual use.