ORIGINAL ARTICLE

Bisphosphonate-related osteonecrosis of the jaw: clinical correlations with computerized tomography presentation

Sharon Elad • Moshe J. Gomori • Noa Ben-Ami • Silvina Friedlander-Barenboim • Eran Regev • Towy S. Lazarovici • Noam Yarom

Received: 16 January 2009 / Accepted: 29 June 2009 / Published online: 15 July 2009 © Springer-Verlag 2009

Abstract The aim of this study was to correlate clinical and computerized tomography (CT) features of bisphosphonate-related osteonecrosis of the jaws (BRONJ). All ONJ patients for whom there was complete CT scan imaging were eligible. Selected clinical parameters retrieved from their medical records were analyzed for correlation with CT parameters. The clinical presentation of BRONJ was supported by findings in CT imaging in 78.3%. The lesion's size on CT correlated with the presence of purulent secretion (p=0.03). When sequestrum was present, the median lesion's size on CT was relatively big (28 mm, range 21–43 mm). The

mandibular canal cortex was never breached. CT has reasonable detection competence for diagnosing BRONJ. Purulent secretion indicates the likelihood that a more extensive involvement will be displayed on CT. A large lesion on CT should raise the index of suspicion for sequestrum. The CT appearance of a continuous cortex of the mandibular canal may serve as a differential parameter between BRONJ and metastasis to the jaw.

Keywords Osteonecrosis · Bisphosphonate · Computerized tomography · Cortex · Mandibular canal · Diagnosis · Imaging

S. Elad (((a) · N. Ben-Ami · S. Friedlander-Barenboim Department of Oral Medicine, Hebrew University—Hadassah School of Dental Medicine, POB 12272, Jerusalem 91120, Israel e-mail: sharon.elad@ekmd.huji.ac.il

M. J. GomoriDepartment of Cli

Department of Clinical Radiology, Hadassah University Medical Center, Jerusalem, Israel

E. Regev

Department of Oral and Maxillofacial Surgery, The Hebrew University-Hadassah School of Dental Medicine, Jerusalem, Israel

T. S. Lazarovici · N. Yarom Department of Oral and Maxillofacial Surgery, Sheba Medical Center, Tel-Hashomer, Israel

N. Yarom

Department of Oral Pathology and Oral Medicine, The Maurice and Gabriela Goldschleger School of Dental Medicine, Tel Aviv University, Tel Aviv, Israel

Introduction

Osteonecrosis of the jaws (ONJ) is a devastating side effect of bisphosphonates therapy. It typically manifests as exposed bone accompanied by pain, swelling, and purulent secretions [1–7]. There are several speculations regarding the pathogenesis, but it remains unclear. Since first described in 2003 [2, 8], several hundred cases of bisphosphonate-related osteonecrosis of the jaws (BRONJ) have been published, mostly related to parenterally administered bisphosphonates, e.g., pamidronate and zoledronate [1–4]. Documentation focusing on the appearance of BRONJ on computerized tomography (CT) is sparse, and the available literature provides insufficient information for accurately assessing the specificity and sensitivity of CT scanning for cases of BRONJ. Moreover, when bone exposure is not apparent, the clinical diagnosis of BRONJ and the determination of its severity are also difficult, as is its differentiation from other diagnoses (for example, metastasis to the jaws or localized reacutization of chronic periodontitis).



At present, panoramic radiography is the primary imaging choice followed by CT. CT scanning, however, was found to be superior to panoramic radiography as it more accurately demonstrates the lesion and its extent [9]. Bianchi et al. [9], however, recently suggested that CT scans are not always diagnostic in the early stages of BRONJ, raising the question of the actual contribution of CT for diagnosing BRONJ. We reasoned that the correlations between CT and clinical findings may contribute to the diagnostic process of BRONJ and may assist in the selection of BRONJ patients for whom a CT evaluation would add important information. Our aim in the current study was to describe the CT appearance of a cohort of patients with BRONJ and to correlate selected clinical parameters with the CT findings.

Materials and methods

From October 2003 to August 2007, 110 bisphosphonatetreated patients with signs and symptoms of BRONJ were referred to the Oral Medicine and Maxillofacial Surgery Clinics of two university-affiliated medical centers in Israel (Hadassah and Sheba). In accordance with the position papers of the American Academy of Oral Medicine and the American Association of Oral and Maxillofacial Surgeons, the diagnosis of BRONJ was based on the medical and dental history of each patient, as well as on the observation of clinical signs and symptoms (pain, erythema, bone exposure, fistula, purulent secretion, sensory abnormality, or swelling) of this pathological process [10]. All included patients had exposed bone in the oral cavity despite 8 weeks of adequate treatment, showed no evidence of local metastasis, and had no prior radiotherapy to the affected region [11]. Another inclusion criterion was an available CT scan of the relevant jaw. These data were recorded and analyzed for all eligible patients. A periodontal probe was used to measure the longest dimension of the lesion. Selected clinical features that were noted during an early phase of the diagnostic process were matched with the CT scan findings during the same time period.

Axial CT images were obtained using various parameters. The slice thickness ranged from 1 to 2.5 mm, the mAs ranged from 40 to 400, and the kVp was 120 for all the examinations. About one quarter of the examinations was performed with intravenous contrast material, and about one third of the studies had multiplanar reconstructions. CT images were evaluated to extract the following information: lesion diameter (the radiological measurement of the largest diameter of the lesion in the axial scans), imaging characteristics of the alveolar bone (lytic/erosive, sclerotic, and mixed), presence of sequestrum, cortical discontinuity, periosteal response, structures (e.g., the cortex of the

mandibular canal and maxillary sinus), and identification of any soft tissues that were involved. For uniformity of interpretation, all images were all evaluated by one neuroradiologist (JMG) who was blinded to the clinical features of each patient.

Statistical analysis

Data were analyzed using descriptive statistics. Comparisons of CT parameters for different subgroups were analyzed with the non-directional t test. Correlations between the clinical and CT parameters were analyzed using analysis of variance. Differences were considered to be significant at a p value of <0.05. The statistical analyses were performed using Statview software version 5.0.1 (StatView, SAS Institute Inc.)

Results

Patient characteristics

Thirty of the 110 patients fulfilled the inclusion criteria and were included in the analysis. Table 1 lists the demographic data, indication for and type of bisphosphonate treatment, and comorbidities. Nineteen (63%) were females, and the median age of the cohort was 67 years (range 53–83 years). The most prevalent pathologies among the patients in the cohort were hematologic malignancies [multiple myeloma (n=11), non-Hodgkin lymphoma (n=2), Waldenstrom macroglobulinemia (n=1), chronic lymphocytic leukemia (n=1) and solid cancer (n=11)].

Bisphosphonate treatment

The three types of bisphosphonates used by the study patients were zoledronate, pamidronate, and alendronate (Table 1). One patient had undergone clodronate treatment in the past. At the onset of BRONJ, 14 patients were being treated with zoledronate (six of them had a history of pamidronate treatment), 11 were receiving pamidronate (one of them had a history of zolendronate treatment), and four patients were receiving alendronate for the treatment of osteoporosis. The median duration of bisphosphonate treatment was 3.5 years (range 8 months to 9 years).

Main complaint and relevant local history

Most patients (17/30, 57%) complained of local pain. Four patients suffered from variable types of sensory loss (dysesthesia, paresthesia) in addition to pain. All four cases of sensory loss were located at the lower jaw. Seventeen (57%) patients had a suspected triggering event, such as



Table 1 Patients characteristics

Patient no.	Gender	Age (years)	Underlying disease	Comorbidities	Type of bisphosphonate	Route of administration	Duration of bisphosphonate use
1	F	83	MM	NIDDM, HTN, asthma	P	IV	NA
2	F	73	RA	HTN, gastric ulcer	A	PO	NA
3	M	55	MM	Benign hypertrophy of prostate, GVHD	Z (past-P)	IV	74 months
4	F	60	MM	None	Z (past-P)	IV	8 years
5	F	76	RA	HTN, UTI, sinus arrhythmia, hypercholesterolemia, duodenal ulcer	A	IV	NA
6	M	70	NHL	NIDDM, HTN	IIDDM, HTN P IV		13 months
7	M	77	Prostatic cancer	NIDDM, HTN Z		IV	NA
8	M	53	NHL	NIDDM	P	IV	2 years with a 6-month break
9	F	73	Waldenstrom macroglobulinemia	HTN	P	IV	8 months
10	F	73	MM	HTN, acute RF, hypothyroidism, peptic ulcer	P	IV	3 years with a 2-month break
11	F	65	CLL	Acute RF, osteoporosis, pneumonia	Z (past-P)	IV	4 years
12	F	59	Osteoporosis	HTN, depression	A	PO	NA
13	M	70	MM	HTN, mild RF	P	IV	NA
14	M	63	MM	COPD	Z (past-P)	IV	5 years
15	F	77	MM	Vertigo P IV		IV	NA
16	F	73	Breast cancer	Hypothyroidism, hypercholesterolemia	Z	IV	NA
17	F	68	Breast cancer	Cholecystitis, hematuria	P	IV	4 years
18	F	68	MM	Hypothyroidism, UTI, hemorrhoids, asthma, osteoporosis, G6PD deficiency, cervicoarthrosis, cholelithiasis	Z (past-P)	IV	4 years
19	F	58	Breast cancer	None	Z	IV	NA
20	F	59	MM	Chronic RF, amyloidosis	Past-Z & past-P	IV	4 years
21	F	55	Breast cancer	None	Z	IV	2 years
22	M	71	Renal cell carcinoma	None	Z	IV	2 years
23	M	57	MM	GVHD	P (past-Z)	IV	9 years
24	F	60	Breast cancer	NIDDM	Z	IV	30 months
25	F	71	Osteoporosis	Glaucoma, asthma, spinal stenosis	A	PO	NA
26	M	59	MM	Amyloidosis, congestive heart failure, Chronic RF	P	IV	6 years
27	F	66	Breast cancer	HTN, anemia, hypothyroidism	P	IV	2 years
28	F	64	Breast cancer	Hypothyroidism	Z (past-P, C)	IV	5 years
29	M	64	Prostatic cancer	NIDDM	Z	IV	3 years
30	M	81	Prostatic cancer	None	Z	IV	3 years

MM multiple myeloma, RA rheumatoid arthritis, NHL non-Hodgkin lymphoma, NA not available, CLL chronic lymphocytic leukemia, NIDDM non-insulin-dependent diabetes mellitus, HTN hypertension, RF renal failure, GVHD graft vs. host disease, UTI urinary tract infection, COPD chronic obstructive pulmonary disease, G6PD glucose-6-phosphate dehydrogenase, P pamidronate at presentation, Z zoledronate at presentation, A alendronate at presentation, C clodronate at presentation, past-P history of pamidronate treatment, past-Z history of zolendronate treatment, IV intravenous, PO per os



tooth extraction and dental implant placement. The median interval between the triggering event and the onset of BRONJ was 12 months (range 0–26 months; it developed immediately after dento-alveolar surgery in five patients).

Clinical presentation

The mandible was involved more often than the maxilla (24 versus 13, respectively; Table 2). The posterior segment of the jaws, i.e., molars and premolars area, was involved more often than the anterior segment, i.e., incisors and canines area (26 versus 11, respectively). Exposed bone, purulent secretion, and swelling were the predominant clinical features (Table 2). Six patients exhibited extraoral manifestations. Eight patients had multiple foci of BRONJ (patients 7, 8, 17, 20, 26, 27, 29, and 30), and it involved both jaws in four patients (patients 17, 20, 29, and 30).

CT evaluation

Twenty-nine lesions (in 26 patients) were observed on the CT scan compared to 37 clinically detected lesions (in 30 patients), yielding a detection level of 78.3%. The median lesion size on CT was 17.5 mm (range 0–43 mm), while the median clinically measured size was 10 mm (range 1.5–40 mm; Fig. 1). There was no significant correlation between the two measurements (p=0.97).

Lesions that appeared larger on CT scans had purulent secretion and intra- or extraoral sinus tracts. There was a significant correlation between the characteristic of purulent secretion and the lesion size depicted on CT (p=0.03). Specifically, the median size of purulent secreting lesions was 19.5 mm (range 0–41 mm) compared to median size of 15.25 mm (range 0–43 mm) for non-secreting lesions. Erythema, swelling, and pain, however, were not statistically correlated with the CT-measured lesion size.

The resolution of CT could detect lesions as small as 1 mm, but there were some "mismatches" between the clinical presentation and the CT findings. In one patient (no. 11), the site of the CT finding was a few millimeters distal to the clinically determined site. In other cases, a clinically manifested lesion was not demonstrated on CT (patients 3, 9, 17, 20, 26, 27, and 30). The lesion of patient 9 was visible on CT, but it was not detectable clinically at the same time. The radiologist reconfirmed his original CT interpretations at the end of the study, i.e., after the clinical and CT "mismatches" were revealed, and so they remained mismatches. These findings reflect the lack of statistical correlation between lesion size on CT scans and the clinical presence of bone exposure (p=0.98).

The majority of cases affecting the bone had a mixed appearance: lysis was combined with sclerosis in 16 out of 29 bony lesions and erosion was combined with sclerosis in 3 out of 29 bony lesions. Sclerosis was often present at the periphery of the lytic focus. Only an osteolytic element, however, was visible in ten lesions: patients 2, 6, 26, 28, 29 (both lesions), and 30 had lytic lesions, and patients 7, 10, and 20 had erosive lesions. Obvious detached sequestrum with marked margins was observed on CT scans in only seven cases. These latter cases involved more extensive lesions with a median diameter of 28 mm (range 21-43 mm) compared with a median diameter of 13 mm (range 0-41 mm) in the cases with no obvious sequestrum on CT (p=0.0006). Discontinuity of the mandibular cortex was seen in 21 out of 30 of the patients (24 out of 29 bony lesions seen on CT), and often, it involved both buccal and lingual cortexes (17 cases). The lesion damaged both the buccal and lingual cortexes in all cases where sequestrum was observed.

Periosteal reaction was observed in only 6 of 29 bony cases. None of the periosteal reactions seen on CT had the appearance of multiple horizontal layers (onion peel appearance). The periosteal reaction was in the shape of a thin smooth layer or an irregular layer of new compact bone.

None of the 24 cases involving the mandibular bone demonstrated any damage to the mandibular canal (i.e., no shifting of the canal, no encroachment of the canal, and no loss of cortex). Slight cortical sclerosis was detected in only one patient (no. 21), which is remarkable considering the massive damage to the adjacent alveolar bone. In another case (patient 13), the canal cortex was preserved and continuous but with localized areas of lower density (Fig. 2).

Of the 29 cases of ONJ displayed on CT, ten were in the maxilla and 19 were in the mandible. Perforation to nearby anatomical cavities was present in six of the former: These six perforated the maxillary sinus and two of them also perforated the nasal cavity. The destructive nature of these lesions was additionally indicated by their relatively large median diameter of 30 mm (range 4–43 mm). Mucosal swelling of the maxillary sinus mucosa was seen in only five cases. The alveolar lesion reached the maxillary sinus wall in these same five cases, while no bone formation was seen in the maxillary sinus adjacent to the alveolar lesion.

Most of the 30 CT evaluations did not use contrast material, but soft tissue changes could still be demonstrated in 14 of the 37 lesions. The sole pathology seen on the CT scan in one patient (number 11) was in the soft tissue, and her soft tissue lesions were mainly swelling. Finally, an extraoral fistula was seen on the CT scan in one case (patient 2).



Table 2 Clinical presentation

Patient no.	Location	Size of presenting lesion (mm)	Presenting symptoms	Extraoral presenting signs	Intraoral presenting signs
1	Maxilla posterior segment	10	Pain	None	Fistula, pus secretion
2	Mandible anterior segment	4	None	Fistula, swelling	Bone exposure, pus secretion
3	Maxilla posterior segment (palate)	2	Pain	None	Bone exposure, swelling, erythema
4 ^a	Mandible posterior segment	20	None	Swelling	Swelling
5	Mandible posterior segment	10	Pain	None	Bone exposure, swelling, fistula, pus secretion
6	Maxilla posterior segment	10	Pain	None	Bone exposure
7	Mandible posterior & anterior segments	10, 4	None	None	Bone exposure
8	Mandible posterior, maxilla posterior segments	10, 10	Pain, neuropathy	Swelling	Erythema
9	Mandible posterior segment	10	Pain	None	None
10	Maxilla posterior segment	1.5	Pain	None	Swelling
11	Mandible posterior segment	3	Pain	None	Swelling, erythema
12	Mandible anterior segment	2	Pain	Swelling	Bone exposure, swelling, pus secretion
13	Mandible posterior segment	Unavailable	None	None	Bone exposure
14	Maxilla anterior segment	4	None	None	Bone exposure, pus secretion
15	Mandible posterior segment	Unavailable	None	None	Bone exposure
16	Maxilla anterior segment	12	None	None	Bone exposure
17	Mandible posterior segment, maxilla posterior segment	26, 2	None	None	Bone exposure, pus secretion
18	Maxilla anterior segment	Unavailable	None	None	Swelling, erythema, pus secretion
19	Mandible posterior segment	3	Pain	None	Bone exposure
20	Mandible posterior segment, maxilla posterior segment	26, 26	None	None	Bone exposure
21	Mandible posterior segment	10	None	None	Bone exposure
22	Mandible- extensive	30	Pain, neuropathy	Swelling, fistula	Bone exposure, swelling, pus secretion
23	Mandible posterior segment	3	Pain, neuropathy	None	Bone exposure, swelling, fistula, pus secretion
24	Maxilla anterior segment	6	Pain	None	Bone exposure
25	Maxilla central segment	Unavailable	Pain	None	Erythema
26	Mandible posterior segments	2,14	Pain	None	Bone exposure
27	Mandible posterior & anterior segments	29,4	Pain, neuropathy	Swelling	Bone exposure
28	Mandible posterior segment	5	Pain	None	Bone exposure, pus secretion
29	Maxilla anterior segment, mandible posterior segment	15, 30	None	None	Bone exposure, pus secretion
30	Maxilla anterior segment, mandible posterior segment	40, 40	None	None	Bone exposure, erythema, pus secretion

^a A large bone sequestrum was revealed during surgical exploration

Discussion

Since it was first described by Marx [2] and Wang et al. [8], BRONJ has become a major concern in the management of patients with multiple myeloma and bone metastases. Although bisphosphonates provide significant protection

against skeletal complications and spare bone pain in these patients [10], BRONJ significantly reduces their oral function and quality of life. The estimated prevalence of BRONJ in patients treated with intravenous bisphosphonates is 4.5–12.8% for those with multiple myeloma and 1.2–12% for those with metastatic breast cancer [4, 12, 13].



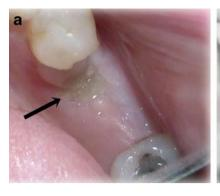

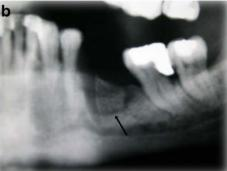

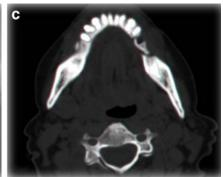

Fig. 1 Bisphosphonate-related osteonecrosis of the mandible. The patient (no. 28) underwent a dental extraction at the same site immediately before the onset of the lesion. **a** Clinical presentation of the bone exposure which is visible adjacent to the first premolar (*arrow*). **b** Cropped panoramic radiograph showing the lesion

extending through the entire crater formed after the second premolar was extracted. **c** A computerized tomographic (*CT*) scan showing bone destruction and not fully undetached necrotic bone, which was not seen as clearly on X-ray as on the CT scan

These studies were performed before adequate prevention strategies for BRONJ were implemented. The estimated occurrence of BRONJ following oral bisphosphonates ranges between 0.7 per 100,000 years of use, as estimated by Merck [14], and one case per a few thousand patients as reported by two groups [15, 16]. Both intravenous and oral bisphosphonates were administered to our study patients. Since the clinical diagnostic criteria for BRONJ are independent of the type of bisphosphonate, the inclusion of BRONJ cases following oral bisphosphonate use probably did not influence the study findings.

The present bicenter study describes the CT presentation of BRONJ and correlates it with selected clinical features of 30 patients with BRONJ. The CT findings matched the clinical diagnosis of BRONJ in 26 individuals (an approximate 78% detection level per lesion and 86% detection level per patient). Furthermore, the CT scan demonstrated

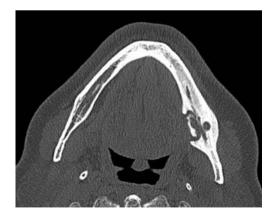

Fig. 2 Bisphosphonate-related osteonecrosis of the mandible. The patient (no. 13) underwent dental surgery at the same site 20 months before the onset of the lesion. The lesion caused massive buccal and lingual damage to the cortex of the mandible (only lingual penetration is seen here). Note the continuity of the cortex of the mandibular canal

the size of alveolar involvement more accurately than was clinically assumed based on the size of bone exposure, and it revealed the full extent of the alveolar lesions compared to the clinical impression of the lesion's size in most cases (Fig. 1). These findings demonstrate that CT is an aid in the assessment of the dimensions and location of a lesion. They suggest that CT imaging may be used for definition of the lesion's margins during its management.

In the eight cases in which clinical diagnosis of BRONJ was not supported with CT findings, the misdiagnosed lesion was localized to the cortex of the alveolar crest in half of the cases. These lesions were superficial and the process was in its acute early stages. In conditions such as these, the CT manifestation of a lesion is more likely to be masked by the normal thick cortex of the alveolar crest. Therefore, in cases of suspected BRONJ located at the periodontal papilla, it is impossible to exclude this diagnosis by CT imaging alone. During clinical follow-up, however, additional signs can be expected to develop, such as bone exposure, and thereby confirm earlier suspicions. The results of our correlations between clinical and CT findings in this study showed that purulent secretion is the only parameter for which CT indicates greater severity and a larger size of the lesion than is seen clinically. Other clinical features, such as the presence of erythema, exposed bone, swelling, or pain, are not predictive for the lesion's actual size as seen on CT.

It is noteworthy that the cortex of the mandibular canal remained intact in all of our cases even where the adjacent alveolar bone showed lytic or sclerotic changes. The appearance of sclerotic margins around the mandibular canal in one of our patients is similar to the description in the report of Phal et al. [17]. In contrast to the resistance displayed by the cortex of the mandibular canal, the cortex of the mandible was often breached and accompanied by simultaneous perforation of buccal and lingual cortex in



most cases. The sparing of the cortex of the mandibular canal was not addressed in a recent CT analysis of 32 BRONJ patients [9], nor did a later study describe the specific presentation of the mandibular cortex or type of mandibular canal involvement [18]. We propose that it may represent a protective feature of the mandible during the pathological bone remodeling process. Considering the recognized destructive effect of metastasis on the cortex of the mandibular canal [19], its absence in bisphosphonaterelated ONJ on CT imaging may thus contribute to differentiating it from metastasis. From a clinical point of view, although the cortex of the mandibular canal was intact in all cases, sensory changes in the chin or lip were present in four of our patients, possibly indicating that mandibular nerve involvement can be present without any manifestation of mandibular canal cortex involvement on CT.

A typical formation of bone on the periosteum and on maxillary sinus mucosa whenever BRONJ is in proximity with the maxillary sinus was suggested in the literature [9]. We did not observe this formation among our patients, and we consider that this may be attributed to the lack of the necessary multiplanar reconstructions for all of the patients.

The current study has the usual limitations of a retrospective investigation. We believe that our data are valuable since there is only one published study on CT in BRONJ patients and there is no report on the application of CT as a diagnostic aid in differentiating BRONJ from metastasis. We recommend that this important issue be further pursued in a prospective study that compares CT representation of BRONJ versus CT representation of metastasis to the jaws as well as the use of contrast material for soft tissue imaging.

It is well known that dento-alveolar surgery is a triggering event for BRONJ [1, 20, 21]. This risk factor was also found among our patients. Therefore, it is recommended to exert special effort to avoid surgical trauma to the alveolar bone in patients who are being treated with bisphosphonates [11]. The American Association of Oral and Maxillofacial Surgeons referred to this risk factor when they suggested in their position paper that sequestrum should be removed without exposing uninvolved bone [11]. CT is a powerful tool for identifying the margins of the sequestrum. In our study, the presence and dimensions of the sequestrum, its proximity to important anatomical structures, and its margins were clearly defined whenever the lesion was observed on CT. Based on accurate information about the margins of the sequestrum, it may be removed without trauma to the adjacent alveolar bone. The added value of CT imaging to determine whether a sequestrum can be safely removed is apparent in cases where the sequestrum is large, but the window through which the alveolar bone is observed is small. In such cases, a clinical evaluation will poorly confirm that sequester is highly mobile. A comparison of the outcomes of sequestrectomy using CT imaging to the outcomes of sequestrectomy based on clinical evaluation alone that will validate the role of CT imaging in the management of BRONJ awaits future studies.

We demonstrated that CT may be of value in a subset of selected patients with BRONJ, but no definitive statement on its true role is currently possible until further prospective studies are carried out. The correlations between clinical and CT findings presented in this study may assist clinicians in interpreting clinical signs of BRONJ, especially the presence of purulent secretion. In addition, we showed that a larger lesion size on CT (median 28 mm) suggests the presence of sequestrum. Nonetheless, some cases are difficult to be diagnosed even with CT imaging, and a meticulous clinical evaluation and follow-up continue to be vital for accurate diagnosis and optimal management. Another interesting CT finding was that in BRONJ, the mandibular canal cortex was resistant to the destructive process of the jaw, unlike in metastases. This finding may be of great diagnostic value considering the risk associated with performing a biopsy in BRONJ patients.

Acknowledgment The authors thank Ms. Esther Eshkol for editorial assistance. The study was based in part on a OMD thesis of Miss Noa Ben-Ami. Dr. Noam Varom received an honorarium from Bayer Israel Ltd.

Conflict of interest The authors declare that they have no conflict of interest.

References

- Ruggiero SL, Mehrotra B, Rosenberg TJ et al (2004) Osteonecrosis of the jaws associated with the use of bisphosphonates: a review of 63 cases. J Oral Maxillofac Surg 62:527–534
- Marx RE (2003) Pamidronate (Aredia) and zoledronate (Zometa) induced avascular necrosis of the jaws: a growing epidemic. J Oral Maxillofac Surg 61:1115–1117
- Migliorati CA, Siegel MA, Elting LS (2006) Bisphosphonateassociated osteonecrosis: a long-term complication of bisphosphonate treatment. Lancet Oncol 7:508–514
- Bamias A, Kastritis E, Bamia C et al (2005) Osteonecrosis of the jaw in cancer after treatment with bisphosphonates: incidence and risk factors. J Clin Oncol 23:8580–8587
- Woo SB, Hellstein JW, Kalmar JR (2006) Narrative [corrected] review: bisphosphonates and osteonecrosis of the jaws. Ann Intern Med 144:753–761
- Wutzl A, Eisenmenger G, Hoffmann M et al (2006) Osteonecrosis of the jaws and bisphosphonate treatment in cancer patients. Wien Klin Wochenschr 118:473–478
- Sanna G, Zampino MG, Pelosi G et al (2005) Jaw avascular bone necrosis associated with long-term use of biphosphonates. Ann Oncol 16:1207–1208
- Wang J, Goodger NM, Pogrel MA (2003) Osteonecrosis of the jaws associated with cancer chemotherapy. J Oral Maxillofac Surg 61:1104–1107



- Bianchi SD, Scoletta M, Cassione FB et al (2007) Computerized tomographic findings in bisphosphonate-associated osteonecrosis of the jaw in patients with cancer. Oral Surg Oral Med Oral Pathol Oral Radiol Endod 104:249–258
- Migliorati CA, Casiglia J, Epstein J et al (2005) Managing the care of patients with bisphosphonate-associated osteonecrosis: an American Academy of Oral Medicine position paper. J Am Dent Assoc 136:1658–1668
- American Association of Oral and Maxillofacial Surgeons (2007)
 American Association of Oral and Maxillofacial Surgeons position paper on bisphosphonate-related osteonecrosis of the jaws. J Oral Maxillofac Surg 65:369–376
- Durie BG, Katz M, Crowley J (2005) Osteonecrosis of the jaw and bisphosphonates. N Engl J Med 353:99–102 discussion 199– 102
- Hoff AO, Toth BB, Altundag K et al (2008) Frequency and risk factors associated with osteonecrosis of the jaw in cancer patients treated with intravenous bisphosphonates. J Bone Miner Res 23:826–836
- American Dental Association (2006) Dental management of patients receiving oral bisphosphonate therapy: expert panel recommendations. J Am Dent Assoc 137:1144–1150

- 15. Yarom N, Yahalom R, Shoshani Y et al (2007) Osteonecrosis of the jaw induced by orally administered bisphosphonates: incidence, clinical features, predisposing factors and treatment outcome. Osteoporos Int 18:1363–1370
- Mavrokokki T, Cheng A, Stein B et al (2007) Nature and frequency of bisphosphonate-associated osteonecrosis of the jaws in Australia. J Oral Maxillofac Surg 65:415–423
- Phal PM, Myall RW, Assael LA et al (2007) Imaging findings of bisphosphonate-associated osteonecrosis of the jaws. AJNR Am J Neuroradiol 28:1139–1145
- Bisdas S, Chambron Pinho N, Smolarz A et al (2008) Biphosphonate-induced osteonecrosis of the jaws: CT and MRI spectrum of findings in 32 patients. Clin Radiol 63:71–77
- White SC, Pharoah MJ (2004) Oral radiology: principles and interpretation. Mosby, St. Louis
- Marx RE, Sawatari Y, Fortin M et al (2005) Bisphosphonateinduced exposed bone (osteonecrosis/osteopetrosis) of the jaws: risk factors, recognition, prevention, and treatment. J Oral Maxillofac Surg 63:1567–1575
- Badros A, Weikel D, Salama A et al (2006) Osteonecrosis of the jaw in multiple myeloma patients: clinical features and risk factors. J Clin Oncol 24:945–952



Copyright of Clinical Oral Investigations is the property of Springer Science & Business Media B.V. and its content may not be copied or emailed to multiple sites or posted to a listserv without the copyright holder's express written permission. However, users may print, download, or email articles for individual use.