

Dental Treatment of a Child With Rubinstein-Taybi Syndrome

Esti Davidovich, DMD, MSc1 Dan Eimerl, MD2 Benjamin Peretz, DMD3

Abstract

Rubinstein-Taybi syndrome (RTS) is a human genetic disorder characterized by mental retardation and physical abnormalities including broad thumbs, big and broad toes, short stature, and craniofacial anomalies. The oral manifestations include small oral opening, pouting lower lip, retro/micrognathia. and higher arched, narrow palate. The purpose of this case report was to demonstrate the complicated dental treatment of a 12-year-old, developmentally disabled girl, living with a foster family, who suffered from RTS, extensive caries, and very poor oral hygiene. The patient demonstrated total lack of cooperation. The dental treatment had been carried out under general anesthesia (GA). Possible problems during GA in such patients are described. Fiberoptic video-assisted bronchoscope was prepared for the GA in case of airway emergency and/or difficult intubation. The GA process was uneventful, despite the extensive treatment delivered to the patient. Prospects for future good oral and dental status in this patient are questionable because of her extreme lack of cooperation. (Pediat Dent 2005;27:385-388)

KEYWORDS: RUBINSTEIN-TAYBI, DENTAL TREATMENT, ORAL MANIFESTATIONS, ANESTHESIA

Received February 14, 2005 Revision Accepted July 26, 2005

ubinstein-Taybi syndrome (RTS) is a human genetic disorder characterized by mental retardation and physical abnormalities including broad thumbs, big and broad toes, short stature, and craniofacial anomalies. ¹⁻⁴ RTS' prevalence in the general population is approximately 1 case per 300,000 persons and is as high as 1 case per 10,000 live births. ⁵ Cantani and Gagliesi ³ reported that RTS is not so rare and is present in approximately 1 in 600 patients seen in mental retardation clinics.

RTS was shown to be associated with disruption of the binding protein for cyclic adenosine monophosphate–response element binding protein (CBP), either by gross chromosomal rearrangements or by point mutations. Translocations and inversions involving chromosome band 16p13.3 form the minority of CBP mutations, whereas microdeletions occur more frequently (about 10%).⁵

There are very few reports in the dental literature describing RTS' oral and dental manifestations.⁷⁻⁹ The main nondental findings were: (1) thin upper lip; (2) small oral opening; (3) pouting lower lip; (4) retro/micrognathia; and, apparently (5) higher arched, narrow palate. Cleft uvula,

cleft palate, or, rarely, cleft upper lip can also be part of the syndrome. The timing of eruption of the primary and permanent dentitions is normal. The same study compared the oral findings of 45 RTS patients living in the Netherlands with findings from the literature, and revealed that 62% of the patients had malpositioned, crowded teeth. Marked caries was found in 36% of the patients.

Possible causes for the caries in these children could be difficulties in providing proper dental care due to the limited mouth opening (and malposition and malformation of the teeth), in addition to patients' noncooperation.⁹ Hypodontia, hyperdontia, and natal teeth may be manifested in RTS. Talon cusps in 73% of all patients and in 92% of all permanent dentitions were found.⁹

The technical difficulties in providing proper dental care to RTS patients may often lead to treatment under general anesthesia (GA). The administration of GA in RTS patients is usually complicated, because the craniofacial abnormalities cause problems in intubation. Cardiac abnormalities and gastroesophageal reflux may also be associated with this syndrome and also need to be considered in the course of GA.¹⁰⁻¹²

The purpose of this case report was to demonstrate:

- the oral and dental manifestations of a 12-year-oldgirl suffering from Rubinstein-Taybi syndrome;
- 2. her dental treatment, with particular emphasis on the medical considerations.

¹Dr. Davidovich is a postgraduate student, and ³Dr. Peretz is clinical associate professor, Department of Pediatric Dentistry, The Hebrew University, Hadassah School of Dental Medicine, Jerusalem, Israel; ²Dr. Eimerl is a staff member, Department of Anesthesiology and Critical Care Medicine, Hadassah Medical Center, Jerusalem, Israel. Correspond with Dr. Peretz at benny@cc.huji.ac.il

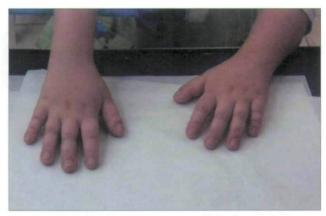

Figure 1. The broad thumbs in a 12-year-old female with Rubinstein-Taybi Syndrome.

Case report

A 12-year-old, developmentally disabled girl was referred to the Department of Pediatric Dentistry at the Hebrew University—Hadassah School of Dental Medicine in Jerusalem, Israel, by her dentist for dental treatment. The patient was diagnosed as suffering from RTS. The patient was treated 4 years earlier under GA and needed additional dental treatment. She had all the characteristic features of RTS:

- 1. mental retardation;
- 2. broad thumbs (Figure 1);
- 3. big and broad toes;
- 4. short stature;
- 5. craniofacial anomalies like microcephaly, ptosis, beaked nose with low-lying philtrum, and epicantic folds (Figure 2).

The patient lived with a foster family and attended a special school.

At the first visit, the patient was very friendly, but refused to be examined. She was rescheduled for examination under conscious sedation (di-

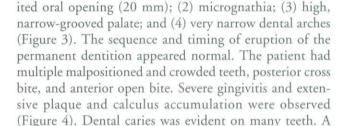

azepam and nitrous oxide). The patient did not fully cooperate, however, and only clinical examination could be

The clinical examination revealed the following: (1) lim-

performed.

Due to the extensive dental treatment, which required several visits, and the lack of cooperation, the patient was scheduled for dental treatment under GA.

black stain could be observed on the posterior teeth.

Orthodontic consultation was made prior to the GA session, and minor treatment was recommended including extraction of premolars. The foster parents, however, refused any orthodontic treatment or, in particular, extractions of permanent teeth.

In the treatment session, 1.5 mg/kg of lidocaine 1%, followed by 1.5 mg/kg of propofol, were administered intravenously via 20 g cannula administered into the back of the patient's hand. Fiberoptic video-assisted bronchoscope was prepared in case of possible difficult airway management. Endotracheal intubation was then performed.

Anesthesia was maintained with isoflurane, carried by a mixture of air and oxygen. The dental treatment progressed uneventfully. Upon completion of the dental treatment (after 3 hours), the patient was extubated and transferred to the recovery room for further observation. Three hours later, she was released to the ward for overnight hospitalization. The patient was released from the hospital the next morning.

During GA, radiographs were taken (Figures 5 to 7), revealing multiple carious lesions—including the lower and upper incisors and impacted lower right second molar—and lack of eruption space of both second mandibular molars.



Figure 2. The craniofacial anomalies of the girl: Beaked nose with low lying philtrum, epicantic folds.

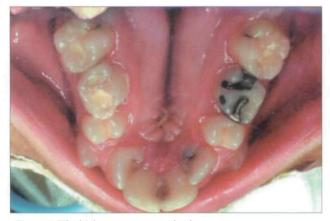

Figure 3. The high, narrow, grooved palate.

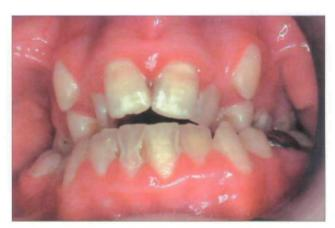

Figure 4. Anterior view demonstrating the multiple malpositioned crowded teeth. Severe gingivitis and extensive plaque and calculus accumulation may be observed. Dental caries was also evident on many teeth, and black stain was observed on her posterior teeth.

The treatment plan included:

- 1. a strict prevention protocol:
 - a. cleaning the teeth;
 - b. fluoride application;
 - c. posttreatment meticulous oral hygiene instructions;
- 2. restorations of all carious teeth.

The posterior teeth were restored with amalgam, while the incisors were restored with composite resin for esthetic consideration.

One week after the treatment, neither pain nor sensitivity were reported. Oral hygiene instructions were given as well as dietary restrictions regarding reducing frequency of sugar consumption. A follow-up examination 6 months later—carried-out under lack of cooperation—disclosed intact restorations, but massive accumulation of plaque in the maxillary anterior region. The foster family could not imply proper oral hygiene. Topical application of Fluoride varnish (Duraphat 2.26% F ion, A. Nattermann & Cie.GmbH, Colonge, Germany) was performed, and the importance of maintaining oral hygiene was emphasized.

Figure 5. A periapical radiograph of the maxillary incisors' area demonstrating the mesial caries on the central incisors.

Discussion

This patient presented the typical manifestations of RTA. In addition, she lived with a foster family and did not maintain any oral hygiene. The foster family experienced extreme difficulties in providing oral hygiene and dental care due to her lack of cooperation. This, in turn, led to visiting a dentist only for emergencies.

The patient presented a high risk for caries due to

cariogenic diet, lack of fluoride application, and poor dental health behavior. These factors, in addition to limited mouth opening, have led to treatment under GA, as recommended in previous reports.

In the present case, potential problems administering the endotracheal tube during GA were expected because of the limited mouth opening, the high-arched palate, and the micrognathia. In addition, the history of recurrent respiratory infections and the evidence for gastroesophageal reflux required extreme caution. Therefore, a fiberoptic video-assisted bronchoscope was prepared. The intubation and the anesthesia process were uneventful, and the fiberoptic video-assisted bronchoscope was not used.

In addition to the anesthesia-related risks, other risks in RTS patients have been reported. These include supraventricular and ventricular dysrhythmias, hypotonia, seizures, respiratory and cardiac failure, ¹²⁻¹⁸ and delayed recovery from GA. ¹⁹ In this case report, recovery from the GA was within the normal range (3 hours), and there were no signs of congenital heart disease—which has been reported in approximately one third of RTS patients. ¹⁴ Thus, no prophylactic antibiotics were necessary.

Extraction of the crowded premolars, as suggested by the orthodontist prior to the dental treatment under GA, was not accepted by the foster parents, even though this may have improved the patient's look and malocclusion. The foster parents feared that the girl's behavior simply would not allow any orthodontic procedures.

Parental cooperation is a key factor in maintaining oral health in children with special needs who face difficulties in taking care of their own health.

In this case report, the authors hypothesized that, because of the radical and dramatic mode of dental treatment under general anesthesia, the foster parents would try harder to maintain the patient's oral hygiene to avoid future dental disease and subsequent treatment, as reported in previous studies. ^{20,21} The girl's difficult behavior, however,

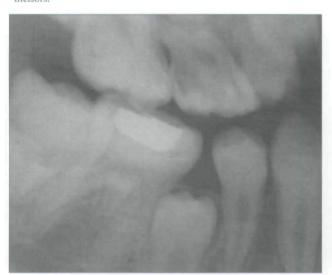

Figure 6. A bitewing of the right side showing the previously performed restorations, the loss of space for the mandibular second premolar and distal caries on the maxillary primary second molar.

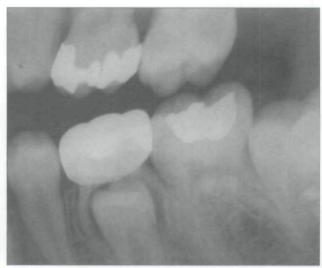

Figure 7. A bitewing of the left side showing the previously performed restorations.

was apparently beyond the foster family's capability. Thus, despite the dental team's frustration, prospects for future good oral and dental status are questionable.

References

- 1. Rubinstein JH, Taybi H. Broad thumbs and toes and facial abnormalities. A possible mental retardation syndrome. Am J Dis Child 1963;105:588-608.
- 2. Hennekam RC, Baselier AC, Beyaert E, Bos A, Blo, JB, Jansma HB, et al. Psychological and speech studies in Rubinstein-Taybi syndrome. Am J Mental Retard 1992;96:645-660.
- 3. Cantani A, Gagliesi D. Rubinstein-Taybi syndrome. Review of 732 cases and analysis of the typical traits. Eur Rev Med Pharmacol Sci 1998;2:81-87.
- 4. Chadwick SM, Asher-McDade C. The orthodontic management of patients with profound learning disability. Br J Orthod 1997;24:117-125.
- 5. Mijuskovic ZP, Karadaglic D: Rubinstein-Taybi Syndrome. Available at http://www.emedicine.com/derm/topic711.htm. Accessed June 2005.
- Coupry I, Monnet L, Attia AA, Taine L, Lacombe D, Arveiler B. Analysis of CBP (CREBBP) gene deletions in Rubinstein-Taybi syndrome patients using real-time quantitative PCR. Hum Mutat 2004;23:278-284.
- 7. Cheung WS. Rubinstein-Taybi syndrome. J Can Dent Assoc 1989;55:821-822.
- Baker MA. Dental and oral manifestations of Rubinstein-Taybi syndrome: Report of a case. J Dent Child 1987;54:369-371.
- Hennekam RC, Van Doorne JM. Oral aspects of Rubinstein-Taybi syndrome. Am J Med Genet Suppl 1990;6:42-47.
- 10. Twigg SJ, Cook TM. Anaesthesia in an adult with Rubenstein-Taybi syndrome using the ProSeal laryngeal mask airway. Br J Anaesth 2002;89:786-787.

- Bozkirli F, Gunaydin B, Celebi H, Akcali DT. Anesthetic management of a child with Rubinstein-Taybi syndrome for cervical dermoid cyst excision. J Anesth 2000;14:214-215.
- 12. Dearlove OR, Perkins R. Anaesthesia in an adult with Rubinstein-Taybi syndrome. Br J Anaesth 2003;90: 399-400.
- 13. Tokarz A, Gaszynski T, Gaszynski W, Arkuszewski P. General anaesthesia for a child with Rubinstein-Taybi syndrome. Eur J Anaesthesiol 2002;19:896-897.
- 14. Isayama S, Nakayama R, Sakamoto M, Ushijima K. General anesthesia for an infant with Rubinstein-Taybi Syndrome. Masui 1997;46:1094-1096.
- Stevens CA, Bhakta MG. Cardiac abnormalities in Rubinstein-Taybi Syndrome. Am J Med Genet 1995; 59:346-348.
- Butler MG, Hayes BG, Hathaway MM, Begleiter MM. Specific genetic diseases at risk for sedation/anesthesia complication. Anesth Analg 2000;91:837-855.
- 17. Stirt JA. Succinylcholine in Rubinstein-Taybi Syndrome. Anesthesiology 1982;57:429.
- 18. Critchley LAH, Gin T, Stuart JC. Anaesthesia in an infant with Rubinstein-Taybi Syndrome. Anaesthesia 1995;50:37-38.
- Dunkley CJA, Dearlove OR. Delayed recovery from general anaesthesia in Rubinstein-Taybi Syndrome. Paediatr Anaesth 1996;6:245-246.
- 20. Sheehy E, Hirayama K, Tsamsouris A. A survey of parents whose children had full mouth rehabilitation under general anesthesia regarding preventive care. Pediatr Dent 1994;16:362-364.
- 21. Peretz B, Faibis S, Ever-Hadani P, Eidelman E. Dental health behavior of children with BBTD treated under GA or sedation and their parents in a recall examination. J Dent Child 2000;67:50-54.

Copyright of Pediatric Dentistry is the property of American Society of Dentistry for Children and its content may not be copied or emailed to multiple sites or posted to a listserv without the copyright holder's express written permission. However, users may print, download, or email articles for individual use.