

21

14

LIBRARY
ITS Dental College Hospital & Research Centre
47, Knowledge Park-III, Greater Noida

Roll No. 9

(2035)

BDS III Prof.

5143

9

B. D. S. Examination, March 2005

ORAL PATHOLOGY & MICROBIOLOGY

Paper III

(BDS-090)



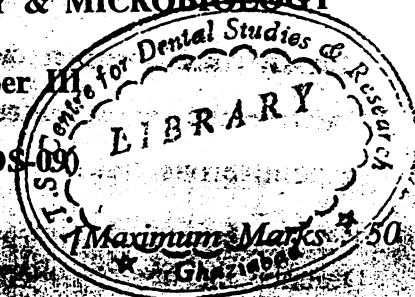

Time: Three Hours]

Note: Attempt *all* questions. Draw labelled diagrams wherever necessary.

Part I

1. Classify the developmental disorders of teeth.
Discuss the amelogenesis imperfecta. 7

Describe the histopathology of the following: 9

- (i) Ameloblastoma
- (ii) Lichen planus
- (iii) Submucous fibrosis.

Op

(2)

3. Write short notes on the following :

9

(i) Osteoradionecrosis

(ii) Fibrous dysplasia

(iii) Residual cyst.

Part II

4. Classify odontogenic cysts of oral cavity. Describe the etiopathology and histopathology of dentigerous cyst.

7

5. Describe the histopathology of the following :

9

(i) Dental caries

(ii) Squamous cell carcinoma

(iii) Pemphigus vulgaris.

6. Write short notes on the following :

9

(i) Aphthous ulcer

(ii) Warthin's tumour

(iii) Bell's Palsy

15
(2095)

Sept 05
Roll No.

BDS III Prof.

5143

B.D.S. Examination, 2005

ORAL PATHOLOGY & MICROBIOLOGY

Paper - III

(BDS-09)

Time : Three Hours]

[Maximum Marks : 50

Note : Attempt **all** questions.

Draw labelled diagrams wherever necessary.

Part-I

1. Discuss the etiology of pulpal diseases. Describe in detail the clinical and histopathological features of Chronic Hyperplastic Pulpitis.

8

2. Classify the odontogenic tumours. Discuss the clinical and histologic features of ameloblastoma.

8

5143 \ 300 \ 2

P.T.O.

13

2

3. Write in brief about :

9
(3+3+3)

- (a) Pleomorphic adenoma
- (b) Erythema Multiforme
- (c) Garre's Osteomyelitis.

Part-II

4. Draw well labelled histological diagrams of :

9
(3+3+3)

- (a) Lichen Planus
- (b) Odontogenic Keratocyst
- (c) Burkitt's Lymphoma.

5. Define dental caries. Discuss its etiopathogenesis.

8

6. Differentiate between :

4+4

- (a) Attrition, Abrasion and Erosion
- (b) Dentigerous Cyst and Radicular Cyst.